

Multivisceral Surgery- Expected cases

Tuesday, June 21, 2011 | Scientific Director: Prof. Dr. B. Lampe



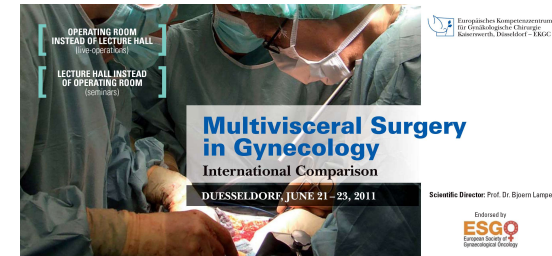

operating room 1	operating room 3	operating room 4	operating room 5
Fujii, Morgan, Egger	Le Blanc, Magrina	Lampe, Piso, Roth	Piso, Lampe, Cliby
Case 1, 43 y. D: Recurrent cervical cancer (upper vagina) P: Colpectomy, vaginal reconstruction with 180° colon - vagina	Case 3, 54 y. D: Endometrial cancer, BMI 40 P: Laps. HE, BSO, LND	Case 5, 62 y. D: Pseudomyxoma peritonei P: Peritonectomy upper / lower abdomen	Case 8, 52 y. D: Ovarian cancer P: Cytoreductive surgery
Case 2, 64 y. D: Cervical cancer FIGO IIa P: Radical hysterectomy acc. to S. Fujii technique, LND	Case 4, 68 y. D: Cervical stump cancer FIGO IIa P: Laps. nerve sparing radical hysterectomy, LND	Case 6, 55 y. D: Cervical cancer P: Anterior exenteration, bladder reconstruction with ileocecal-pouch (or ileum-pouch), omentum-flap, possibly 180° colon - vagina	Case 9, 47 y. D: Recurrent ovarian cancer P: Cytoreductive surgery left/ right upper abdomen
		Case 7, 69 y. "stand by" D: Ovarian cancer P: Cytoreductive surgery	